

# Unilateral Primary Congenital Lymphedema of the Upper Limb in an 11-Month-Old Infant: A Clinical and Pharmacological Perspective

Girish Gulab Meshram<sup>1\*</sup>, Neeraj Kaur<sup>2</sup>, Kanwaljeet Singh Hura<sup>3</sup>

<sup>1</sup>Department of Pharmacology, Postgraduate Institute of Medical Education and Research and Dr Ram Manohar Lohia Hospital, New Delhi, India; <sup>2</sup>Department of Radiology, The University of Texas Health Science Centre, San Antonio, Texas, USA; <sup>3</sup>Department of Paediatrics, Richmond University Medical Centre, Staten Island, New York, USA

## Abstract

**Citation:** Meshram GG, Kaur N, Hura KS. Unilateral Primary Congenital Lymphedema of the Upper Limb in an 11-Month-Old Infant: A Clinical and Pharmacological Perspective. Open Access Maced J Med Sci. <https://doi.org/10.3889/oamjms.2018.261>

**Keywords:** Congenital lymphedema; Decongestive therapy; Pharmacotherapy

**\*Correspondence:** Dr. Girish Gulab Meshram M.D., Department of Pharmacology, Postgraduate Institute of Medical Education and Research and Dr. Ram Manohar Lohia Hospital, New Delhi 110001, India. Email: [drgirish23@yahoo.co.in](mailto:drgirish23@yahoo.co.in)

**Received:** 06-Mar-2018; **Revised:** 21-Aug-2018; **Accepted:** 30-Aug-2018; **Online first:** 18-Sep-2018

**Copyright:** © 2018 Girish Gulab Meshram, Neeraj Kaur, Kanwaljeet Singh Hura. This is an open-access article distributed under the terms of the Creative Commons Attribution-NonCommercial 4.0 International License (CC BY-NC 4.0)

**Funding:** This research did not receive any financial support

**Competing Interests:** The authors have declared that no competing interests exist

**BACKGROUND:** Lymphedema is the accumulation of a protein-rich fluid in the interstitial space due to reduced lymph transport capacity. Congenital primary lymphedema affecting only one of the upper limbs is a rarity.

**CASE REPORT:** We present a case of an 11-month-old infant presenting with swelling of the right upper limb, which had gradually progressed over the past five months. Lymphoscintigraphy was suggestive of lymphatic blockade in the right upper limb. All other investigations were within normal limits. A diagnosis of primary congenital lymphedema affecting the right upper limb was made. The patient was managed conservatively with complex decongestive therapy and was requested regular follow-up. The lymphedema did not increase within four months of follow-up.

**CONCLUSIONS:** Complex decongestive therapy is the cornerstone of the management of primary congenital lymphedema. New investigational therapies such as leukotriene B4 antagonists hold a promise for patients with lymphedema.

## Introduction

Lymphedema is a chronic localised swelling caused due to excessive accumulation of lymphatic fluid in the interstitium and resulting from defective lymphatic drainage [1]. Lymphedema can be primary or secondary. Primary lymphedema results from developmental abnormalities leading to pathological lymphatics. Secondary lymphedema is an acquired dysfunction of normally developed lymphatics [1] [2]. Congenital subtype of primary lymphedema is defined as swelling that has an onset at birth up to two years [3]. Primary congenital lymphedema affects the lower limbs in the majority of the cases, and unilateral involvement of one of the upper limbs is a rarity [4].

We present a case of an 11-month-old infant with primary congenital lymphedema affecting the right upper limb in isolation.

## Case report

An 11-month-old infant presented to the department of paediatrics with a swelling of the right upper limb. The swelling was first noticed by the parents at around seven months after birth and had been gradually growing since then (Figures 1 and 2). No history of fever, trauma, pain, surgery, rash, drug

intake or weight loss was present. The parents of the patient did not have a consanguineous marriage. The family history of the presence of similar swellings in other close family members was absent. The height and weight of the infant were appropriate for his age. The general examination did not reveal any abnormality. Local examination of the right upper limb showed nonpitting, nontender oedema without any signs of inflammation. Radial, ulnar, and brachial pulses were palpable. No abnormal growth was found in the axillae or breasts. Generalized lymphadenopathy was absent. Examination of the left upper limb, both lower limbs, and genitalia did not reveal any abnormality. Routine blood and urine tests were within normal limits. Liver, kidney, and thyroid function tests were within normal ranges.



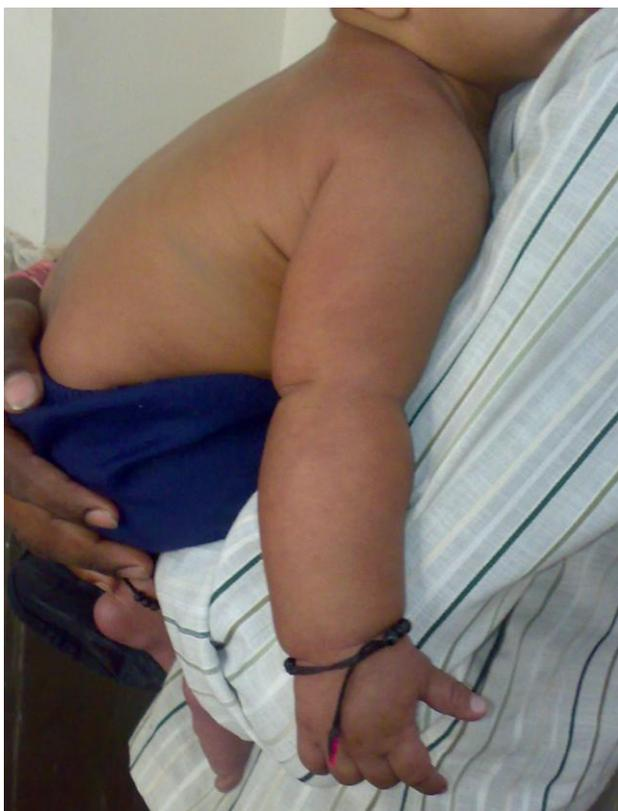

Figure 1: An 11-month-old infant with unilateral lymphedema of the right upper limb

Peripheral blood smear and antigenic testing for microfilariae were negative. Duplex ultrasound of the right upper limb, chest X-ray, HRCT of the chest did not reveal any abnormalities. Lymphoscintigraphy was suggestive of lymphatic blockade in the right upper limb. Based on the clinical features, and investigations a diagnosis of primary congenital lymphedema affecting the right upper limb was made.

The patient was treated conservatively and was advised regular follow-up. Conservative management included elevation of the affected limb, compression bandages, and skin care. The lymphedema did not show any progression in the next four months of follow-up.



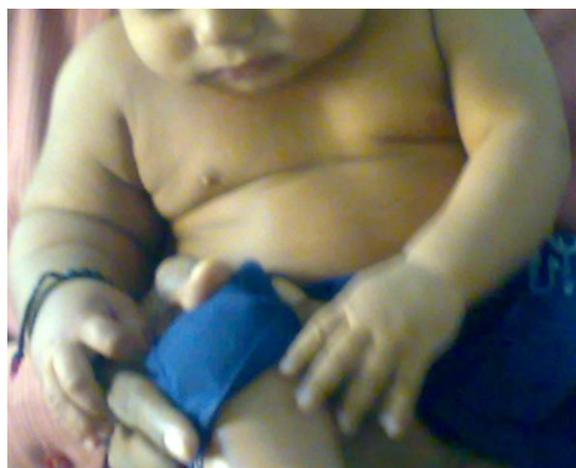

Figure 2: Unilateral swelling of the right upper limb

## Discussion

Primary lymphedema has an estimated prevalence of 1.15 per 100000 [5]. It is categorised according to the age of onset as congenital (before two years), praecox (before 35 years), and tarda (after 35 years) [1] [2]. Isolated involvement of one of the upper limbs is one of the rarest forms of congenital lymphedema as 92 % of cases of congenital lymphedema involve the lower extremities [4] [6].

Around 20 genes have been identified to be associated with primary lymphedema. Some of these genes include FLT4, VEGFR3, FOXC2, CCBE1, GCJ2, SOX18, GATA, and PNP14 [7]. Genetic mutations explain only around one-third of the cases of primary lymphedema, mostly of inherited forms. These genes encode/regulate proteins of the vascular endothelial growth factor receptor-3, and other tyrosine kinase receptors and exert their effects via the RAS/MAPK and the PI3/AKT pathways [7] [8]. Genetic analyses for truncating the affected gene were not carried out in our patient due to his financial constraints. Some diseases such as filariasis, soft-tissue tumours, Kippel-Trenaunay syndrome, and chronic venous insufficiency mimic isolated primary lymphedema of the upper limb. In each of these conditions, the swelling progresses gradually and painlessly over a period of weeks or months [9]. Each of these conditions were systematically ruled out in our patient through the clinical history, examination, and appropriate investigations.

Management of primary lymphedema is done via decongestive lymphatic therapy, which includes an intensive and maintenance phase. Both these phases include the use of compression bandages, therapeutic exercises, skin care, manual lymphatic drainage, and patient education [10]. Our patient did not show any increase in lymphedema after undergoing a month of intensive and three months of maintenance

decongestive therapy. However, the parents of the child were advised monthly follow-ups and look out for an increase in the size of the swelling, signs of inflammation, hyperkeratotic skin lesions, and verrucous growths.

Currently, there is no effective pharmacotherapy for primary lymphedema. Short-term administration of diuretics is found to be effective in some patients in the initial stages of lymphedema. Long-term administration of benzopyrones increases hydrolysis and absorption of tissue proteins at the site of lymphedema. Intra-arterial autologous lymphocyte injection is suggested to enhance the proteolysis of extracellular proteins and reduce lymphedema in some reports. Zinc supplementation and low-fat diet were found to be effective in reducing lymphedema in a few reports. Use of propranolol has been suggested to improve some symptoms of lymphedema in a report. Surgical interventions such as debulking procedures, resection approach, buried-dermal flaps, microsurgical techniques, and liposuction are rarely indicated due to their low success rates. Surgical therapy is usually tried only when conservative management has failed [1] [11].

Preclinical evidence suggests that exogenous injection of human recombinant vascular endothelial growth factor C restores lymphatic flow. Also, adipose-derived stem cells have shown potential in lymphedema therapy [12]. Drugs targeting the PI3/AKT/mTOR signalling pathway such as mechanistic target of rapamycin inhibitors are also being evaluated for reducing lymphedema in some somatic overgrowth disorders [2]. Leukotriene B4 affects lymphangiogenesis in animal models and is elevated in patients with lymphedema. Hence, drugs antagonising the effect of leukotriene B4 such as ketoprofen, and bestatin are presently being evaluated in Phase-2 of clinical trials [13].

In conclusion, primary congenital lymphedema affecting only one of the upper limbs is an extremely rare disorder. Conservative management via decongestive therapy prevented further progression of the lymphedema in our patient. Investigational therapeutic agents such as leukotriene B4 antagonists provide an exciting prospect for patients with lymphedema.

## References

1. Szuba A, Rockson SG. Lymphedema: classification, diagnosis and therapy. *Vasc Med*. 1998; 3:145-156. <https://doi.org/10.1177/1358836X9800300209> PMID:9796078
2. Jones GE, Mansour S. An approach to familial lymphoedema. *Clin Med (Lond)*. 2017; 17:552-557. <https://doi.org/10.7861/clinmedicine.17-6-552> PMID:29196357
3. Heinig B, Lotti T, Tchernev G, Wollina U. Hereditary lymphedema of the leg – a case report. *Open Access Maced J Med Sci*. 2017; 5:451-453. <https://doi.org/10.3889/oamjms.2017.082> PMID:28785330 PMCid:PMC5535655
4. MEC McFarlane. Primary upper limb lymphedema: case report of a rare pathology. *Perm J*. 2017; 21:16-010. <https://doi.org/10.7812/TPP/16-010>
5. Smeltzer DM, Sticker GB, Schirger A. Primary lymphedema in children and adolescents; a follow-up study and review. *Pediatrics*. 1985; 76:206-218. PMID:4022694
6. Goss JA, Maclellan RA, Beijnen UEA, Greene AK. Resolution of primary lymphedema: a case report. *Plast Reconstr Surg Glob Open*. 2017; 5:e1223. <https://doi.org/10.1097/GOX.0000000000001223> PMID:28280665 PMCid:PMC5340480
7. Brouillard P, Boon L, Vikkula M. Genetics of lymphatic anomalies. *J Clin Invest*. 2014; 124:898-904. <https://doi.org/10.1172/JCI71614> PMID:24590274 PMCid:PMC3938256
8. Mendola A, Schlögel MJ, Ghalamkarpour A, Irrthum A, Nguyen HL, Fastré E, Bygum A, Van Der Vleuten C, Fagerberg C, Baselga E, Quere I. Mutations in the VEGFR3 signalling pathway explain 36% of familial lymphedema. *Molecular syndromology*. 2013; 4(6):257-66. <https://doi.org/10.1159/000354097> PMID:24167460 PMCid:PMC3776465
9. Simonian SJ, Morgan CL, Tretbar LL, Blondeau B. Differential diagnosis of lymphedema. In: *Lymphedema: diagnosis and treatment* (Tretbar LL, Morgan CL, Lee BB, Simonian SJ, Blondeau B, eds.). Springer, London, UK, 2007:12-20.
10. Korpan MI, Crevenna R, Fialka-Moser V. Lymphedema: a therapeutic approach in the treatment and rehabilitation of cancer patients. *Am J Phys Med Rehabil*. 2011; 90:S69-75. <https://doi.org/10.1097/PHM.0b013e31820be160> PMID:21765266
11. Ogawa Y. Recent advances in medical treatment of lymphedema. *Ann Vasc Dis*. 2012; 5:139-144. <https://doi.org/10.3400/avd.ra.12.00006>
12. Takeda K, Sowa Y, Nishino K, Itoh K, Fushiki S. Adipose-derived stem cells promote proliferation, migration, and tube formation of lymphatic endothelial cells in vitro by secreting lymphangiogenic factors. *Ann Plast Surg*. 2015; 74:728-736. <https://doi.org/10.1097/SAP.000000000000084> PMID:24401810
13. Tian W, Rockson SG, Jiang X, Kim J, Begaye A, Shuffle EM, et al. Leukotriene B4 antagonism ameliorates experimental lymphedema. *Sci Transl Med*. 2017; 9:eal3920.